Comparision Between Subciliary Incision and Infraorbital Incision for Inferior Orbital Rim Fracture

B. SARAVANA KUMAR, BALA KRISHNAN, ABU DAKIR, VIJAY EBENEZER, MUTHUMANI and WAIKHOM ARVIND

Department of Oral and Maxillofacial Surgery, Sree Balaji Dental College and Hospital, Bharath University, Pallikaranai, Chennai-600100, India

DOI: http://dx.doi.org/10.13005/bpj/726

(Received: August 15, 2015; accepted: September 20, 2015)

INTRODUCTION

Orbital fractures account for 40% of craniofacial injuries; of the four walls of the orbit, the floor, which is extremely thin, is the most frequently injured. Orbital floor fractures can be broadly classified as pure or impure blowout fractures; the first are isolated orbital floor fractures, and the second are also associated with an orbital rim fracture, involving other skeletal elements: zygomatic, frontal, nasoethmoidal, or maxillary bones¹. There are different approaches for management of inferior orbital rim fracture namely the subciliary, mid lower eyelid or subtarsal and infraorbital incisions. These approaches leave behind a scar which may be cosmetically disfiguring at times². The first reports in the literature of open reduction of infraorbital rim and floor fractures through use of a subciliary incision was first described by Converse in 1944³.

The subciliary incision is placed about 2mm caudal to the ciliary line. Dissection may proceed in three different ways: the skin flap (in which the orbicularis muscle is divided at the level of the infraorbital rim), the non stepped skin – muscle flap (in which the orbicularis muscles is divided at the same level of the skin incision) and the stepped skin - muscles flap(in which the orbicularis muscle is divided 2 to 3 mm below the level of the skin incision). Keeping the pretarsal fibers of the orbicularis muscle attached to the tarsal plate, and assisting in the maintenance of the eyelid position and its contact with the globe; in other words, it presumably helps preventing ectropion and scleral show⁴.

The infraorbital incision is typically placed in a skin crease at the junction of the thin eyelid skin and the thicker cheek skin, overlying the inferior orbital rim. The orbicularis muscle is divided at this same level⁵.

Scarophobic patient and history of keloid formation are considered relative contraindications to the subciliary incision.

MATERIALS AND METHOD

A total of 6 patients were selected who had undergone treatment for the inferior rim fractures. Patients who fulfilled our criteria were enrolled and analyzed. The procedure to be performed were explained , followed by written consent.

Subciliary approach procedure

A subciliary skin incision was made 2mm below and parallel to the lid-margin, beginning near the punctum and extending 5-8mm past the lateral canthus in a skin crease. The dissection was carried directly down to the tarsal plate, separating the preseptal orbicularis oculi fibers from it. Once the tarsal plate was cleared of orbicularis fibers, the orbital septum, held tense by upward traction on the previously placed lid marginsutures, was likewise separated from the preseptal orbicularis by spreading the two layers with scissors. The dissection followed the orbital septum down to the inferior orbital rim. A 5-8mm incision through the orbicularis fibers underlying the lateral extension of the skin incision permitted the skin- muscle flap to be retracted away from the fractured site easily, without danger of tearing the lower eyelid skin. After the exposure of the fracture reduction of the fracture was done and fixed by plates and screws. After fracture repair, a 4-0 absorbable vicryl suture reapproximated the orbicularis muscle; skin closure done 5-0 ethilon.

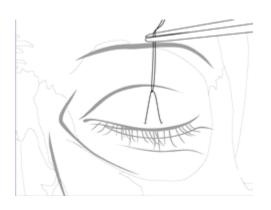

Fig. 1: Protecting the globes

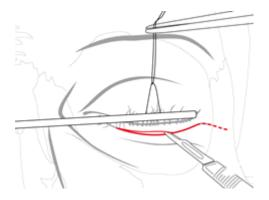

Fig 3: Incision placed

Infraorbital approach procedure

Infraorbital incision is placed on the skin. In the skin crease along the infraorbital ridge from the medial canthus to the lateral canthus. If an extension is required in the lateral side it should be along the line of minimal skin tension along the zygomatic bone. The incision should not cross the

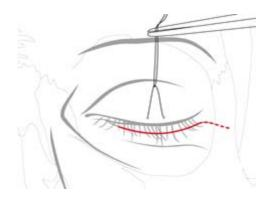

Fig 2: Marking the incision line

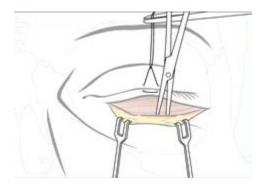

Fig 4: Dissection

lateral canthus to avoid cutting the lymphatic channels that will lead to excess postoperative edema. The infraorbital incision is typically placed in a skin crease at the junction of the thin eyelid skin and the thicker cheek skin, overlying the inferior orbital rim. The orbicularis muscles is divided in this same level⁶.

474

DISCUSSION

The average distance between the scar and the ciliary margin was 2.4 mm for the Subciliary Incision and 9.6 mm for the Infraorbital Incision. Bähr et al.7 found an average distance of 1.5 mm for the subciliary incisions and 9.5 mm for the infraorbital incisions. Regarding the scar appearance, the rate of unnoticeable scars is significantly higher when the higher incisions subciliary are used instead of the infraorbital incision. As far as it could be ascertained, there are no other studies comparing the esthetic appearance of the scars among these types of incisions, but the superiority of the scar appearance when subciliary incisions are used is also corroborated by Heckler et al.8, who analyzed 154 subciliary incisions and found that in 100% of the cases, the scar appearance was considered to be excellent. Bähr et al. reported that the occurrence of chronic edema is an approach-dependent phenomenon based on the observation of a higher incidence of chronic lid edema as far as the incision was more inferiorly placed. A possible explanation for this edema distribution is that lower incisions interrupt larger lymphatic vessels, thus being responsible for a greater amount of chronic edema⁹.

Netscher et al.¹⁰, in a prospective study of 20 subciliary incisions, found a scleral show rate of 70%. Smith and Wood-Smith¹¹ reported that with an incision placed below the tarsus, avoiding the orbicularis' pretasal fibers, a vertical shortening of the lid is less likely than with the subciliary incision, since the vertical shortening deformity seems to be causally related to the tonus of the orbicularis oculi muscle in its tarsal portion. The occurrence of ectropion and sclera show seems to related with the type of flap rather than the kind of incision, since subciliary when used with the stepped skin muscle flap, preserve the pretarsal portion of the orbicularis attached to the tarsal plate. There are many other factors that may contribute to the occurrence of vertical shortening, such as preexisting lid laxity, hypoplastic zygoma and relative globe protrusion^{12,13}. According to Bähr et al. the advantages of the infraorbital incision regarding the low risk of vertical shortening of the lower eyelid with the advantages of the subciliary incision regarding the formation of unnoticeable scars. Ellis III and Zide¹⁴, supported by their vast clinical experience, have suggested the use of the subciliary incision because of the unnoticeable scar that generally results from it, associated with the stepped skin-muscle flap, in order to prevent the occurrence of ectropion.

CONCLUSION

The present study suggests the superiority of the subciliary incisions, and advocates their use instead of the infraorbital incision, since the subciliary showed rates of unnoticeable scars higher than the infraorbital incision and no statistically significant difference in ectropion, scleral show or chronic edema rates were found between the two types of incision. In order to prevent vertical shortening of the lower eyelid, the use of a stepped skin-muscle flap or any other preventive measure, such as the use of a Frost suture, is suggested.

REFERENCES

- Manson PN, Ruas E, Illif N, Yaremchuk M. Singleeyelid incision for exposure of the zygomatic bone and orbital reconstruction. *Plast Reconstr Surg* **79**: 120-126 (1987).
- Kim S, Helen LM, Chung SH, Kook K, Juan Y, Lee S. Repair of medial orbital wall fracture: transcaruncular approach. *Orbit* 24: 1-9 (2005).
- Rohrich RJ, Janis JE, Adams WP, Jr. Subciliary versus subtarsal approaches to orbitozygomatic fractures. *Plast Reconstr*

Surg 111: 1708-1714 (2003).

- Rohrich RJ, Janis JE, Adams WP. Subciliary versus subtarsal approaches to orbitozygomatic fractures. *Plast Reconstr Surg.* 111: 1708-14 (2003).
- Holtmann B, Wray RC, Little AG. A randomized comparison of four incisions for orbital fractures. *Plast Reconstr Surg.* 67: 731-7 (1981).
- 6. Rohrich RJ, Janis JE, Adams WP. Subciliary

versus subtarsal approaches to orbitozygomatic fractures. *Plast Reconstr Surg.* **111**:1708-14 (2003)

- Bähr W, Bagambisa FB, Schlegel G, Schilli W. Comparison of transcutaneous incisions used for exposure of the infraorbital rim and orbital floor: a retrospective study. *Plast Reconstr Surg.* **90**: 585-91 (1992).
- Werther JR. Cutaneous approaches to the lower lid and orbit. *J Oral Maxillofac Surg.* 56: 60-5 9 (1998).
- Bähr W, Bagambisa FB, Schlegel G, Schilli W. Comparison of transcutaneous incisions used for exposure of the infraorbital rim and orbital floor: a retrospective study. *Plast Reconstr Surg.* **90**: 585-91 (1992).
- Netscher DT, Patrinely JR, Peltier M, Polsen C, Thornby J. Transconjunctival versus transcutaneous lower eyelid blepharoplasty:

a prospective study. *Plast Reconstr Surg.* **96**:1053-60 (1995).

- Converse JM, Smith B, Wood-Smith D. Orbital and naso-orbital fractures. In: Converse, John Marquis. Reconstructive plastic surgery. 2. ed. Filadélfia: Saunders; . 768-70 (1972).
- Werther JR. Cutaneous approaches to the lower lid and orbit. *J Oral Maxillofac Surg.* 56: 60-5 (1998).
- Carraway JH, Mellow CG. The prevention and treatment of lower lid ectropion following blepharoplasty. *Plast Reconstr Surg.* 85: 971-81 (1990).
- Ellis III E, Zide MF. Periorbital approaches. In: Ellis III E, Zide MF. Surgical approaches to the facial skeleton. Media: Williams & Wilkins; 9-37 (1995).