Pattern of Distribution in Facial Nerve in the Benign Parotid Gland Tumors

NADER SAKI1, LILA MASHALI1, SOAD FAZELI2 and SOHEILA NIKAKHLAGH1*

¹Associated Professor of Otolaryngology, Head and Neck Surgery, Hearing & Speech Research Center, Ahvaz Jundishapur University of Medical Sciences, Ahvaz, Iran.

²Medical Student ,Hearing & Speech Research Center, Ahvaz Jundishapur University of Medical Sciences, Ahvaz, Iran.

*Corresponding author E-mail: nikakhlagh.s@gmail.com, Nikakhlagh-s@ajums.ac.ir

DOI: http://dx.doi.org/10.13005/bpi/555

(Received: February 10, 2015; accepted: March 10, 2015)

ABSTRACT

Generally in any parotid surgery it is necessary to identify the trunk and branches of the facial nerve. For damage to this nerveor its branches may have irreparable consequences. The purpose of this study was to evaluate the frequency of anatomical variation of facial nerve branching in patients undergoing parotid surgery. 94 patients undergone parotid surgery in Imam Khomeini Hospital of Jondishapur Universityof Ahvaz from September 2011 to September 2014 were studied. All patients had benig nunilateral parotid surgery. During surgery and dissection, the parotid glands of the patients were photographed and the anatomy of the facial nerve and its branches in the parotidglands of patients were interpreted. The schematic picture of the anatomy of thefacial nerve within the parotidg land was drawn. The images were divided into three groups: type A, Band C.: The number of patients with a variety of nerve type A was 25, type B,47and type C,22. The comparison between the nerve and sexusing the Chi-square test showed that there is no significant relationship between gender and type of nerve (P value = 0.6). The range of the patients' age was 25-65years. In this study no newlandmark was found and of the 94 patients, 25 (26%) weretypeA, 47 (50%) type B and 22 (24%) typeC. In the parotid surgery, if the anatomical variation of facial nerve is kept in the mind, the adverse effects and damage to the facial nerve and its branches can be avoided. More accurate and complete study of the anatomical nerve branching can benefitall types of surgery involved in the area.

Key words: Parotid Gland Tumor, Facial Nerve, Anatomical Variation of Branches.

INTRODUCTION

The facial motor nerve is a very important an atomical and surgical element in the head and neck surgery. Its anatomical knowledge is very important for various reasons. This nerve usually has five branches and a complicated anatomy. In addition, its anatomical variety and branches are great. In the parotid gland surgery, it is necessary to describe the ear and the traumaticlesions of the parotid fully or partially to avoid its damage¹⁻³. The most common causes of paralysis of this nerve are the iatrogenic injury during surgery of the

mandibular and parotid regions⁴⁻⁶. Damage to the facial nerve is usually irreversible and irreparable. Except in a limited way, and with some techniques, the nerve function improves. The terminal branches of the facial nerve are associated with parotid gland and pass through the center of the gland, so the anatomy offacial nerve and its relationship with the parotid gland is very important. For example parotid cancer with more than 4cm is situated exactly on the facial nerve main trunk. So because of the little space between the mastoid process and the cancerous parotid gland, working on this are aisextremely difficult⁷. Another example of the

importance of afull identification off acial nerve is in parotid gland surgery, in which the parotidgl and iscloseto the extra-cranial region of the facialnerve⁸. generally in any parotidsurgery, the identification of the facial nerve trunk is a need. Damage to this nerve or pullingitmay result inirreparable consequences⁹. The fullanatomical knowledge of this nerve is essential for preventing its damage and facial muscle paralysis. The purpose of this study was to recognize the frequency of anatomical variations off acial nerve and its branches in patients under going parotid surgery.

MATERIALS AND METHODS

Ninety four patients undergoing parotid surgery in Ahwaz Imam Khomeini Hospital from September 2011 to September 2014 were studied. This study was approved by the ethics committee of the University. Information on age and sex of the patients were recorded. All patients had unilateral benign parotidectomy. The number of male patientswas 51 and female patients, 43. The average of patients' age 25-65 years old was calculated. During surgery photographs were taken fromthe parotid gland dissection and facial nerve anatomy in patients with parotid gland was interpreted. Information about patternof the facial nerve branching and other anatomical findings in the parotid gland associated with facial nerve that can be a newland mark for identifying the nerve was extracted. Schematic illustrations of the anatomical variation of facial nerve and its branches with in the parotidgland were drawn. The images were divided in to three groups: type B, A and C. Results in the presence or absence of new landmarks, the frequency and percentage of relative frequency of each of the images, display of the pattern of facial nerve were reported. The relationship between the frequency of nerve branches and gender categories were analyzed by Chi-square test.

RESULTS

Totally 94 patients under went unilateral parotid surgery. The patients were examined in terms of the anatomical variation of the facial nerve branching. Patients with variation nerve type A were 25. Type B, 47 and type C, 22. The comparison between the nerve and sexusing the Chi-square test showed that there is no significant relationship between gender and the type of nerve (P value = 0.6). Age range of the patients was 25 to 65 years old. In this study, a newland mark was not found. Of 94 patients, 25(26%) were type A, 47 (50%) typeB

Table 1: The frequency of facial nerve branches variation in terms of gender

Sex	Facial nerve	Frequency (%)
Male (n= 51)	А	13 (25%)
	В	25 (49%)
	С	13 (25%)
Female (n= 43)	Α	12(27.9%)
	В	22 (51.2%)
	С	9 (20.9%)

Table 2: The frequency of two and three branches of the facial nerve in different studies

Author	Sample size(N)	Bifurcation(%)	Trifurcation(%)
Davis et al., 1956 (10)	350	100	-
Park and Lee, 1977 (11)	111	95.6	4.4
Katz and Catalano, 1987 (12)	100	100	-
Kopuz et al., 1994 (13)	50	82	18
Ekinci, 1999 (14)	27	81.4	18.6
Salame et al., 2002 (15)	46	97.8	2.2
Tsai and Hsu, 2002 (16)	108	100	-
Kwak et al., 2004 (17)	30	86.7	13.3
Kalycioglu et al., 2014 (18)		81.3	18.7
Present Study	94	76	24

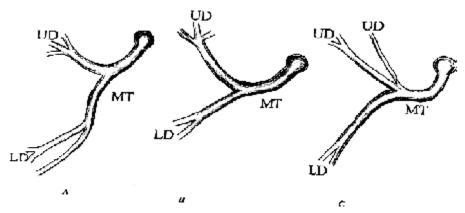

MT, Maintrunk; UD, upper division; LD, lower division

- A) Where the upper and lower trunks of the facial nerve divide, closely followed by the bifurcation of the marginal and cervical branches.
- B) Where the upper and lower trunks divide and then branch into their respective divisions.
- C) Branching of the upper division immediately after the bifurcation of the upper and lower divisions

Fig. 1: The facial nerve anatomy in the parotid gland found in 94 patients underwent parotidectormy

and 22(24%) typeCwas observed. Figure 1 shows the frequency offacial nerve branching anatomical variation observed in 94 patients.

DISCUSSION

The parotid surgery success depends on identifying and preserving the facial nerve2, so perfect knowledge of the nerve and its variable branches is necessary. In the study of Faroog Ahmed and his colleagues, 57 parotid glands were dissected, from which 5/89% of the facial nerve are divided into five types and 5/10% are not included in any of these types. In All these types, the trunk of the facial nerve in parotid gland is divided into the upper and the lower branches. Highertypes have greater complexity in terms of the number of the branches of the facial nerve and the relationships between them¹⁹. Thetypes of the present study are not similar to the types described in the study carried out by Faroog et al. Among 94 patients with parotid surgery, three types of nervewere identified (Fig 1). The highest frequency is related to nerve type B (50%). Nerve type C in the present study, has not been reported in any of the previous studies.In nerve type C after the nerve trunk, the facial nerve is divided into three branches (Fig 1-C).In most of the previous studies, the schematic drawing of the facial nerve was divided into 5 types. Indifferent studies the frequency of each of the identified schematic drawingsfound in the studied samples were reported. In addition, no relationship was found between gender and anatomic nerve (P value= 0.6). This findingis consistent with study carried out by Kalyciogluet al.concerning bifurcation and trifurcation of facial nerve,in our study, bifurcation was of a higher frequency. In other studies, bifurcation was also the most frequent (Table 2). However in some of the facial nerve studies, trifurcation was not found¹⁰⁻¹⁹.

CONCLUSION

If we get familiar with the different facial nerve branching during thesurgery of the parotid gland, the adverse effects of damage to this nerve and its branches can be avoided. More accurate and more complete studies of the anatomy and thebranching of this nervewill be beneficial to all types of surgery involved in its area.

ACKNOWLEDGMENTS

The present study is result of the General partitioning Thesis Number D/1747. Thus I would like to thank the Deputy of Research and Technology, Ahvaz Jundishapur University of Medical Sciences for their great support.

REFERENCES

- Gupta S, Mends F, Hagiwara M, Fatterpekar G, Roehm PC. Imaging the facial nerve: a contemporary review. *Radiology research* and practice. 2013: 248039 (2013). Epub 2013/06/15.
- Harris TJ. Localization of the facial nerve in parotid surgery. ANZ journal of surgery. 71(12): 701-2 (2001). Epub 2002/03/22.
- Wong DS. Surface landmarks of the facial nerve trunk: a prospective measurement study. ANZ journal of surgery. 71(12): 753-6 (2001). Epub 2002/03/22.
- Batra AP, Mahajan A, Gupta K. Marginal mandibular branch of the facial nerve: An anatomical study. Indian Journal of Plastic surgery: official publication of the Association of Plastic Surgeons of India.
 43(1): 60-4 (2010). Epub 2010/10/07.
- O'Brien CJ. Facial nerve localization in parotid surgery. ANZ journal of surgery. 72(5): 370 (2002). Epub 2002/05/25.
- Toure S, Vacher C, Bertrand JC. [Anatomy of the marginal mandibular branch of the facial nerve]. Revue de stomatologie et de chirurgie maxillo-faciale. 105(3):149-52 (2004). Epub 2004/06/24. Etude anatomique du rameau marginal de la mandibule du nerf facial.
- Yokoyama J, Ooba S, Fujimaki M, Anzai T, Kojima M, Ikeda K. Impact of removing mastoid process for advanced parotid cancer on facial nerve identification, preservation and reconstruction. *Head & face medicine*. 10: 6 (2014). Epub 2014/03/05.
- Sharma R, Sirohi D. Proximal and distal Facial nerve exploration during superficial parotidectomy. *Journal of maxillofacial and* oral surgery. 9(2): 150-4 (2010). Epub 2010/ 06/01.
- Saha S, Pal S, Sengupta M, Chowdhury K, Saha VP, Mondal L. Identification of facial nerve during parotidectomy: a combined anatomical & surgical study. Indian journal of otolaryngology and head and neck surgery : official publication of the Association of Otolaryngologists of India. 66(1): 63-8 (2014). Epub 2014/03/08.
- 10. Davis RA, Anson BJ, Budinger JM, Kurth LR.

- Surgical anatomy of the facial nerve and parotid gland based upon a study of 350 cervicofacial halves. *Surgery, gynecology & obstetrics.* **102**(4): 385-412 (1956). Epub 1956/04/01.
- Park IY, Lee ME. A morphological study of the parotid gland and the peripheral branches of the facial nerve in Koreans. Yonsei medical journal. 18(1): 45-51. Epub 1977/01/01 (1977).
- Katz AD, Catalano P. The clinical significance of the various anastomotic branches of the facial nerve. Report of 100 patients. *Archives of otolaryngology—head & neck surgery.* 113(9): 959-62. Epub 1987/09/01 (1987).
- Kopuz C, Turgut S, Yavuz S, Ilgi S. Distribution of facial nerve in parotid gland: analysis of 50 cases. Okajimas folia anatomica Japonica. 70(6): 295-9 (1994). Epub 1994/03/01.
- Ekinci N. A study on the branching pattern of the facial nerve of children. *Kaibogaku* zasshi Journal of anatomy. **74**(4): 447-50 (1999). Epub 1999/09/25.
- Salame K, Ouaknine GER, Arensburg B, Rochkind S. Microsurgical anatomy of the facial nerve trunk. *Clinical Anatomy*. **15**(2): 93-9 (2002).
- Tsai SC-S, Hsu H-T. Parotid neoplasms: diagnosis, treatment, and intraparotid facial nerve anatomy. *The Journal of Laryngology* & Otology. 116(05): 359-62 (2002).
- Kwak HH, Park HD, Youn KH, Hu KS, Koh KS, Han SH, et al. Branching patterns of the facial nerve and its communication with the auriculotemporal nerve. Surg Radiol Anat. 26(6): 494-500 (2004).
- Kalaycioglu A, Yeginoglui G, Ertemoglu Oksuz C, Uzun O, Kalkisim SN. An anatomical study on the facial nerve trunk in fetus cadavers. *Turkish journal of medical* sciences. 44(3): 484-9 (2014). Epub 2015/ 01/07.
- Farooq Ahmed FA, Muhammed Ehsanul Haque, Riaz Ahmad, Imran Ahmed, Nabila Kaukab. Facial nerve; pattern of distribution in the parotid gland. *Professional Med J.* 12(1): 85-90 (2005).